CASE REPORTS

(CC BY-SA) 😇 😳 💿

UDC: 616.1-08 DOI: https://doi.org/10.2298/VSP200508061D



Balloon angioplasty of cardiac vein in a patient treated by cardiac resynchronization therapy

Balon angioplastika srčane vene kod bolesnika lečenog primenom kardioresinhronizacione terapije

Predrag Djurić*[†], Zorica Mladenović*[†], Dragan Drobnjak*, Marijan Spasić*, Zoran Jović*[†], Ivica Djurić*, Predrag Bogdanović*, Radoslav Romanović*[†], Goran Milašinović^{‡§}

*Military Medical Academy, Clinic for Cardiology and Urgent Internal Medicine, Belgrade, Serbia; [†]University of Defence, Faculty of Medicine of the Military Medical Academy, Belgrade, Serbia; [‡]Clinical Center of Serbia, Referral Pacemaker Center, Belgrade, Serbia; [§]University of Belgrade, Faculty of Medicine, Belgrade, Serbia.

Abstract

Introduction. Cardiac resynchronization therapy (CRT) reduces mortality and hospitalization in patients with symptomatic heart failure and left bundle branch block (LBBB) on optimal drug therapy. Among all, the reasons for "non-response" to CRT pacemaker could be the failure to achieve optimal left ventricular (LV) lead position due to severe curve or stenosis/occlusion of the target vein. Case report. We presented a 79-old-male patient, New York Heart Association (NYHA) class III, with atrial fibrillation, chronic coronary syndrome (CCS), and prior myocardial infarction. The patient underwent coronary artery bypass surgery and mechanical prosthetic aortic valve implantation. He was indicated for CRT. The patient's venogram revealed ostial/proximal severe curve and stenosis of the posterolateral vein, the only vein of coronary sinus that led to anatomically optimal LV segment for stimulation. After the balloon angioplasty of the curved and stenotic portion of the target vein with compliant balloon 4.0×30 mm, a satisfactory and stable position of quadripolar LV lead was achieved. Conclusion. Compliant balloon angioplasty could be a safe and efficient way to override severe coronary vein stenosis in some CRT cases.

Key words:

angioplasty, balloon; cardiac resynchronization therapy; coronary sinus; heart failure.

Apstrakt

Uvod. Kardioresinhronizaciona terapija (CRT) smanjuje smrtnost i broj hospitalizacija kod bolesnika sa simptomatskom srčanom insuficijencijom i blokom leve grane (LBBB) koji su na optimalnoj terapiji lekovima. Jedan od razloga za "nereagovanje" (non-response) posle ugradnje CRT pejsmekera može biti neuspeh u postizanju optimalnog položaja elektrode koja stimuliše levu komoru zbog izražene krivine ili stenoze/okluzije ciljne vene. Prikaz bolesnika. Prikazan je muškarac, starosti 79 godina, New York Heart Association (NYHA) klase III, sa atrijalnom fibrilacijom, hroničnim koronarnim sindromom (CSS) i preležanim infarktom miokarda koji je hirurški revaskularizovan sa implantacijom veštačke mehaničke aortne valvule. Bolesniku je indikovana ugradnja CRT pejsmejkera a venogramom mu je detektovana ostijalno/proksimalna teška krivina i stenoza posterolateralne vene koronarnog sinusa, anatomski jedine vene za optimalnu stimulaciju leve komore. Posle balonangioplastike zakrivljenog i stenotičnog dela ciljne vene sa komplijantnim balonom 4.0 × 30 mm, postignuta je zadovoljavajuća i stabilna pozicija kvadriplolarne elektrode za stimulaciju leve komore. Zaključak. U nekim slučajevima CRT, komplijantna balon angioplastika bi mogla biti siguran i efikasan način za prevazilaženje teške stenoze vene koronarnog sinusa.

Ključne reči: angioplastika, balonska; srce, terapija, resinhronizaciona; koronarni sinus; srce, insuficijencija.

Correspondence to: Predrag Djurić, Military Medical Academy, Clinic for Cardiology and Urgent Internal Medicine, Crnotravska 17, 11 000 Belgrade, Serbia. E-mail: predrag.a.djuric@gmail.com

Introduction

Cardiac resynchronization therapy (CRT) is a Class I indication for treatment of patients with symptomatic systolic heart failure (HFrEF) and QRS > 150 ms and left bundle branch block (LBBB) QRS morphology, on optimal drug therapy ¹.

One of the main reasons for "non-response" on CRT is suboptimal lead placement due to impassable target vein because of vein anatomy, i.e. severe curve or/and thrombosis/stenosis/occlusion, which occurs in 1-4% of the cases ². One of the non-routine options is to use percutaneous transluminal coronary angioplasty (PTCA) balloon.

Case report

We presented a case of a 79-year-old male patient, New York Heart Association (NYHA) class III, with a history of hypertension, chronic coronary syndrome (CCS), prior myocardial infarction. The patient underwent coronary artery bypass surgery together with implantation of a mechanical prosthetic aortic valve six years ago.

The electrocardiogram (ECG) showed permanent atrial fibrillation (AF) and complete LBBB, with a QRS duration of 180 ms and ECG signs of the antero-apical scar. Echocardiography revealed reduced left ventricular (LV) ejection fraction (LVEF) 30%, dilated LV end-diastolic diameter (LVEDD) 61 mm, LV end-systolic diameter (LVESD) 45 mm with mechanical dyssynchrony, and normal function of the mechanical prosthetic aortic valve. Since the patient had no history of ventricular tachycardia or ventricular fibrillation and on ambulatory 24-hours HOLTER monitoring only isolated ventricular premature beats (VPBs) were recorded, a CRT pacemaker was intended to be implanted.

Right ventricular lead (TendrilTM STS, St. Jude Medical, 58 cm) was implanted via a cephalic vein and placed on the mid interventricular septum with satisfactory electrical parameters. On coronary sinus (CS) balloon-assisted venography (introducing sheath: AcuityTM Pro, Boston Scientific, 9F, 54 cm, plus Balloon catheter, model 6747, Boston Scientific), posterolateral branch was identified with a good distal diameter reaching the posterolateral LV segment of the latest activation. Unfortunately, the proximal tortuosity and sharp curve (Figure 1) made the vein unpassable with quadripolar (QUARTETTM 1458Q-86, St. Jude Medical), or also with bipolar lead (QUICKFLEXTM 1258T-86, St. Jude Medical). The vein was made passable only with coronary wire 0.014 Fr (ASAHI SION, 180 cm). Subselecting introducing sheath (Attain Select IITM 90⁰, Medtronic) with two different curves also failed to achieve the passage of the lead. Finally, we solved the problem with the compliant percutaneous transluminal angioplasty (PTCA) balloon (Sprinter LegendTM Medtronic) 4.0×30 mm, which was introduced and placed into the proximal part of the posterolateral vein with gradual expansion up to 12 atmospheres (Figure 2).

During the inflation of the PTCA balloon, vein stenosis (probably due to local thrombus) was confirmed, and after the dilatation, the quadripolar LV lead (QUARTETTM 1458Q-86, St. Jude Medical) easily reached the desired destination (Figure 3). The electrical parameters for LV lead on the anatomically optimal position were acceptable (P4/M3 threshold 0.625V/0.4 ms, without phrenic nerve stimulation).

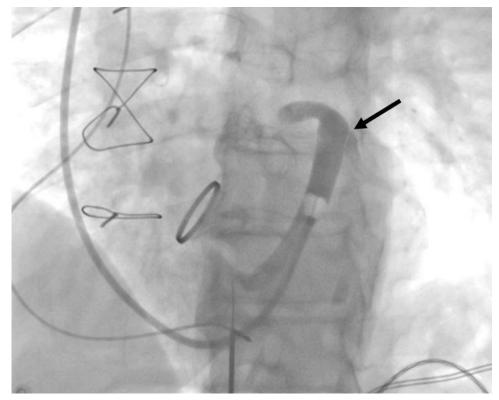

Fig. 1 – Venogram of the coronary sinus. Note the stenosis of the proximal segment of the posterolateral vein.

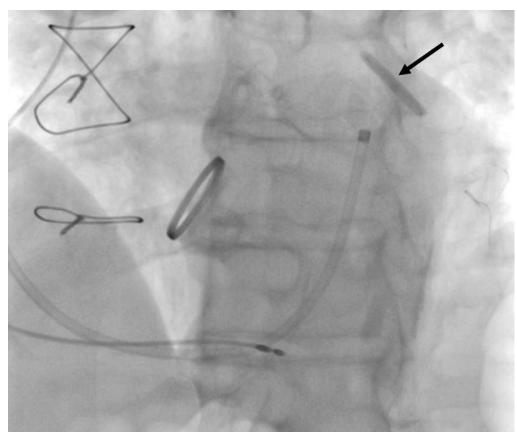

Fig. 2 – Venous angioplasty into the ostial and proximal part of posterolateral vein with compliant percutaneous transluminal coronary angioplasty balloon (Sprinter LegendTM Medtronic) 4.0 × 30 mm.

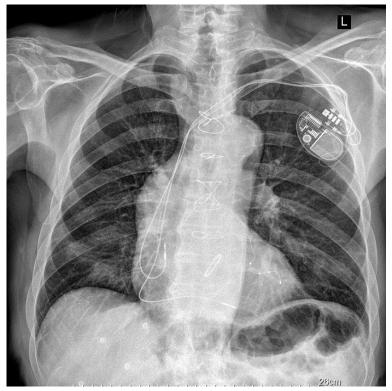

Fig. 3 – Successful implantation of quadripolar left ventricular electrode (QUARTETTM 1458Q-86, St. Jude Medical) after balloon dilatation of proximal segment of posterolateral vein.

Finally, the atrial lead (TendrilTM STS, St. Jude Medical, 52 cm) was implanted since the realistic chance of sinus rhythm in the follow-up period was expected due to a left atrial diameter of less than 50 mm, and a pulse generator (Quadra Allure MPTM St. Jude Medical) was placed in standard subclavicular subcutaneous pocket.

The patient was discharged from the hospital the next day without complication and with QRS narrowed for 40 ms, with normal biventricular capture (according to the lead V1/2). After four months of follow-up, the patient was referred as a clinical "responder" (LVEF improved up to 45%), with evident signs of reverse remodeling, having one NYHA class less and better tolerance of effort.

Discussion

Although CRT is clearly indicated $^{3-5}$ in patients with symptomatic HFrEF and optimal drug treatment, having complete LBBB with a QRS duration > 150 ms, in sinus rhythm (Class IA) or atrial fibrillation (Class IIA), randomized controlled trials $^{6.7}$ reported 7.5–10% of unsuccessful implantation due to failure of pacing the LV lead on optimal and stable position.

We presented a case of a 79-year old male patient with permanent atrial fibrillation, a mechanical prosthetic aortic valve with an indication for CRT pacemaker, with the proximal stenosis of the posterolateral coronary vein, which aggravated optimal LV lead positioning. After venous angioplasty with a compliant PTCA balloon, optimal and stable position of quadripolar LV lead was achieved.

Multiple studies have reported the utility of applying interventional principles and equipment in coronary venous circulation to accomplish optimal biventricular stimulation^{8,9}. Luedorff et al. ¹⁰ showed on retrospective analysis in a single-center with 705 CRT cases that in 3.5% of the cases, venous angioplasty (balloon 3.0 mm in size usually) was

- Ponikonski P, Voors AA, Anker SD, Bueno H, Cleland JGF, Coats AJS. 2016 ESC Guidelines for the diagnosis and treatment of acute and chronic heart failure: The Task Force for the diagnosis and treatment of acute and chronic heart failure of the European Society of Cardiology (ESC) Developed with the special contribution of the Heart Failure Association (HFA) of the ESC. Eur Heart J 2016; 37(27): 2129–200.
- Mullens W, Grimm R.A, Verga T, Dresing T, Starling RC, Wilkoff BL, et al. Insights from a Cardiac Resynchronization Optimization Clinic as Part of a Heart Failure Disease Management Program. J Am Coll Card 2009; 53(9): 765–73.
- Priori SG, Blomström-Lundqvist C, Mazzanti A, Blom N, Borggrefe M, Camm J, et al. 2015 ESC Guidelines for the Management of Patients With Ventricular Arrhythmias and the Prevention of Sudden Cardiac Death: The Task Force for the Management of Patients With Ventricular Arrhythmias and the Prevention of Sudden Cardiac Death of the European Society of Cardiology (ESC). Endorsed By: Association for European Paediatric and Congenital Cardiology (AEPC). Eur Heart J 2015; 36(41): 2793–867.
- Bristow MR, Saxon LA, Boehmer J, Krueger S, Kass DA, De Marco T, et al. Comparison of Medical Therapy, Pacing, and Defibrillation in Heart Failure (COMPANION) Investigators. Cardi-

needed and successfully performed. Moreover, the collateral veins could be also dilated in case of occlusion of big coronary vein branches, using small diameter guidewires and balloons ¹¹ to retrogradely approach the target zone of the latest activation of LV, but which is a risky, delicate, and prolonged procedure.

Some authors propose placing the stent on the stenotic portion of the vein (after the dilatation), but this could lead to post-procedural vein occlusion in a short follow-up period with further deterioration of LV ventricle function, which would diminish the positive effect of CRT. Such a case was described in a case report by Jachec´ et al. ¹², making these options obscure and potentially dangerous.

On the other hand, some implanters perform stent implantation in the veins parallel to the LV lead, but for other reasons than stenosis ¹³ (to prevent lead dislodgement). In that case, the potential huge technical and clinical problem would arise in case an extraction was needed. Therefore, one should carefully analyze cost-benefit before the decision.

Finally, since the importance of reaching the optimal LV segment for LV stimulation was well established and recently again emphasized (in 69% of lateral or posterolateral segments) ¹⁴, the present case report, which is an example of a non-routine approach and has not been published up to now in domestic journals, showed a relatively easy and safe way to solve the problem of unpassable target vein by using only simple PTCA balloon. In our opinion, a compliant balloon is better than a non-compliant or semi-compliant balloon primarily because of safety issues with polyolefin copolymer material.

Conclusion

In the case of vein stenosis, which precludes placement of LV lead, balloon angioplasty is a relatively easy and safe approach to facilitate the CRT procedure.

REFERENCES

ac-resynchronization therapy with or without an implantable defibrillator in advanced chronic heart failure. N Engl J Med 2004; 350(21): 2140–50.

- Cleland JG, Daubert JC, Erdmann E, Freemantle N, Gras D, Kappenberger L, et al. The effect of cardiac resynchronization on morbidity and mortality in heart failure. N Engl J Med 2005; 352(15): 1539–49.
- Moss AJ, Hall WJ, Cannom DS, Klein H, Brown MW, Daubert JP, et al. Cardiac-resynchronization therapy for the prevention of heart-failure events. N Engl J Med 2009; 361(14): 1329–38.
- Tang AS, Wells GA, Talajic M, Arnold MO, Sheldon R, Connolly S, et all. Resynchronization-Defibrillation for Ambulatory Heart Failure Trial (RAFT) Investigators. Cardiac-resynchronization therapy for mild-to-moderate heart failure. N Engl J Med 2010; 363(25): 2385–95.
- Worley SJ. Implant Venoplasty: Dilation of Subclavian and Coronary Veins to Facilitate Device Implantation: Indications, Frequency, Methods, and Complications. J Cardiovascular Electrophysiol. 2008; 19(9): 1004–7.
- Soga Y, Ando K, Yamada T, Goya M, Shirai S, Sakai K, et al. Efficacy of Coronary Venoplasty for Left Ventricular Lead Implantation. Circ J 2007; 71(9): 1442–5.

- Luedorff G, Grove R, Kranig W, Thale J. Different venous angioplasty manoeuvres for successful implantation of CRT devices. Clin Res Cardiol 2009; 98(3): 159–64.
- Abben RP, Chaisson G, Neir V.Traversing and dilating venous collaterals: a useful adjunct in left ventricular electrode placement. J Invasive Cardiol 2010. 22 (6): E93–6.
- 12. Jachec' W, Wojciechowska C, Tomasik A, Gala A, Kubiak G, Kawecki D, et al. Case Report: Therapeutic percutaneous transluminal angioplasty with a stenting procedure of a stenosed great cardiac vein in a patient with dilated cardiomyopathy submitted to biventricular pacemaker implantation. Cor et Vasa. 2013; 55: E541–4.
- Oto A, Aytemir K, Okutucu S, Canpolat U, Sabiner L, Ozkutlu H. Percutaneous coronary sinus interventions to facilitate implantation of left ventricular lead: a case series and review of literature. J Card Fail 2012; 18(4): 321–9.
- Ypenburg C, van Bommel RJ, Delgado V, Mollema SA, Bleeker GB, Boersma E, et al. Optimal left ventricular lead position predicts reverse remodeling and survival after cardiac resynchronization therapy. J Am Coll Cardiol. 2008; 52(17): 1402–9.

Received on May 8, 2020 Accepted June 2, 2020 Online First June, 2020